Lungs



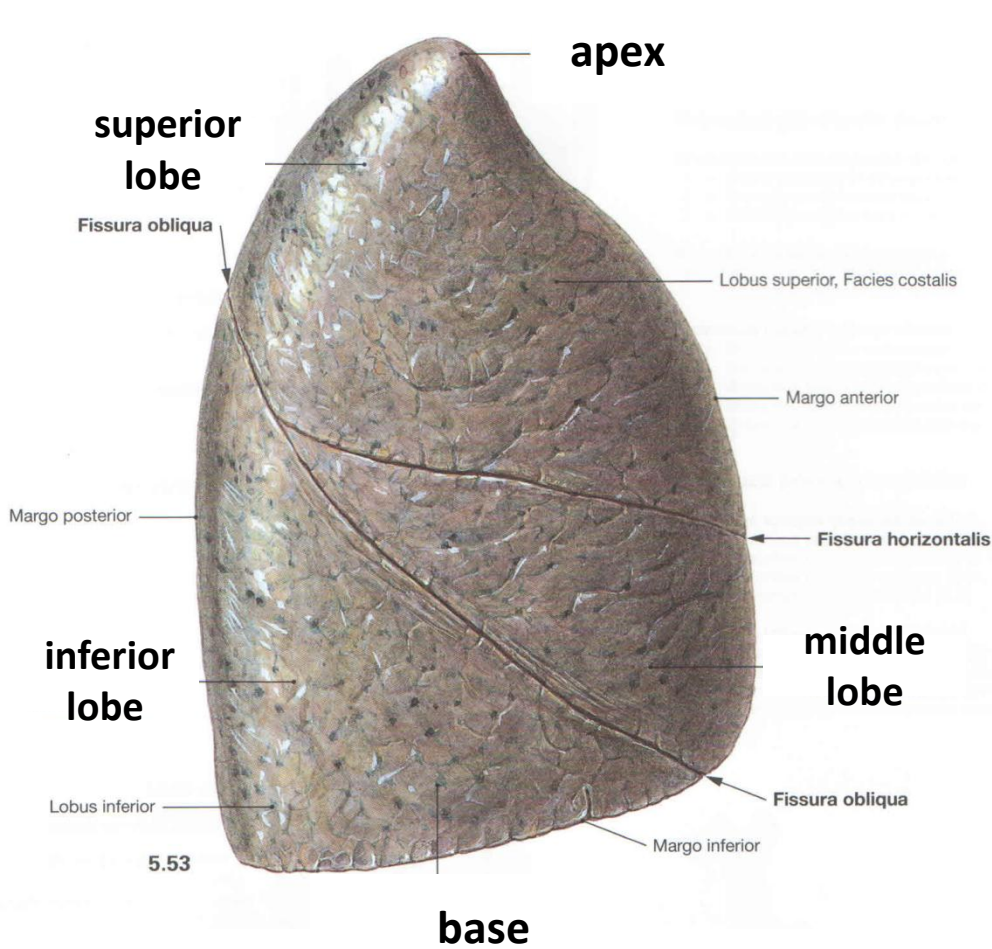

Source: Putz and Pabst: Sobotta

Surfaces: costal, diaphragmatic, mediastinal



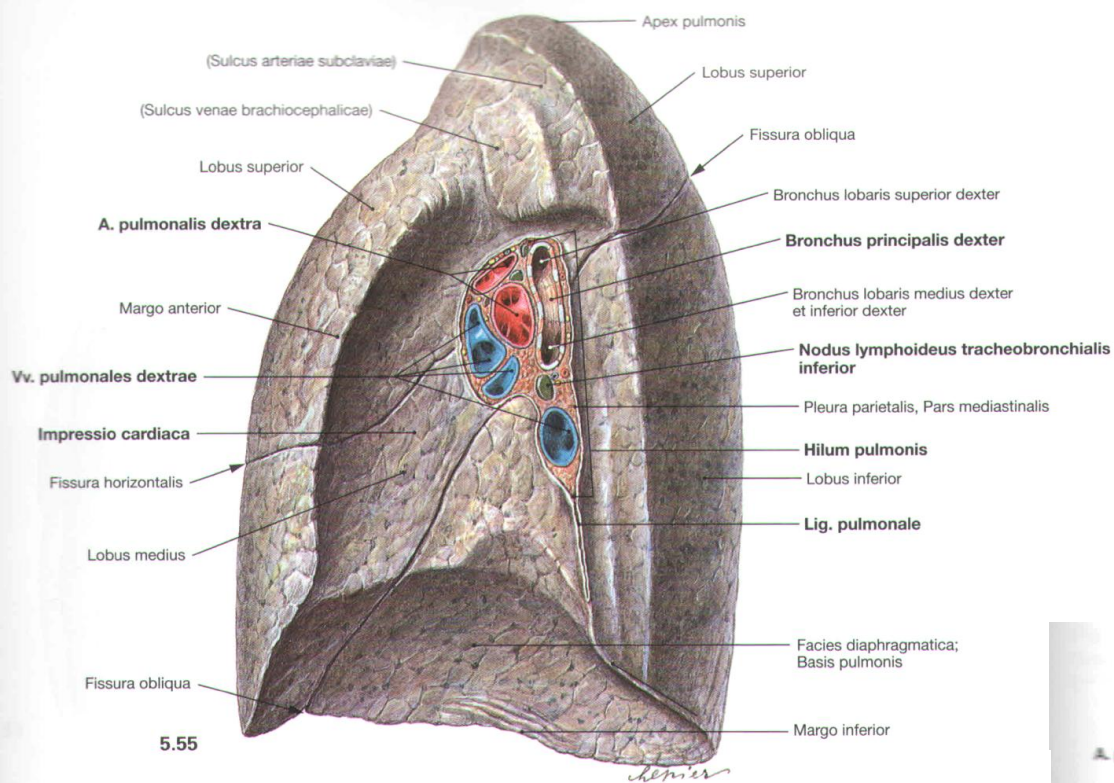

Hilum of the lung:

- principal bronchus
- pulmonary artery
- pulmonary veins
- bronchial vessels
- nerves
- lymphatic vessels



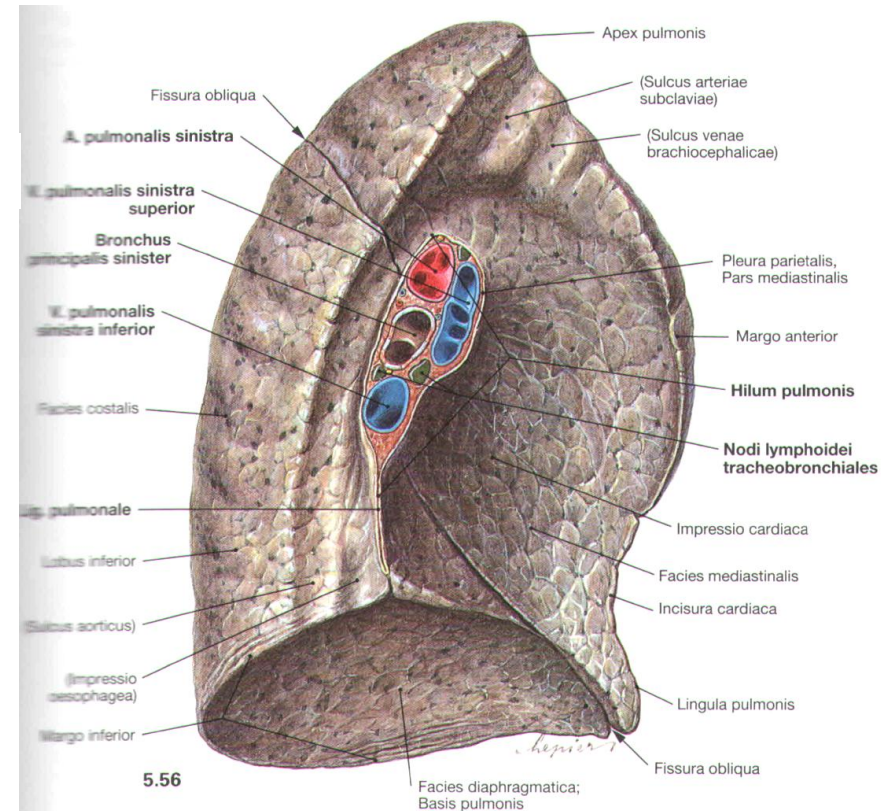

Right lung

Left lung



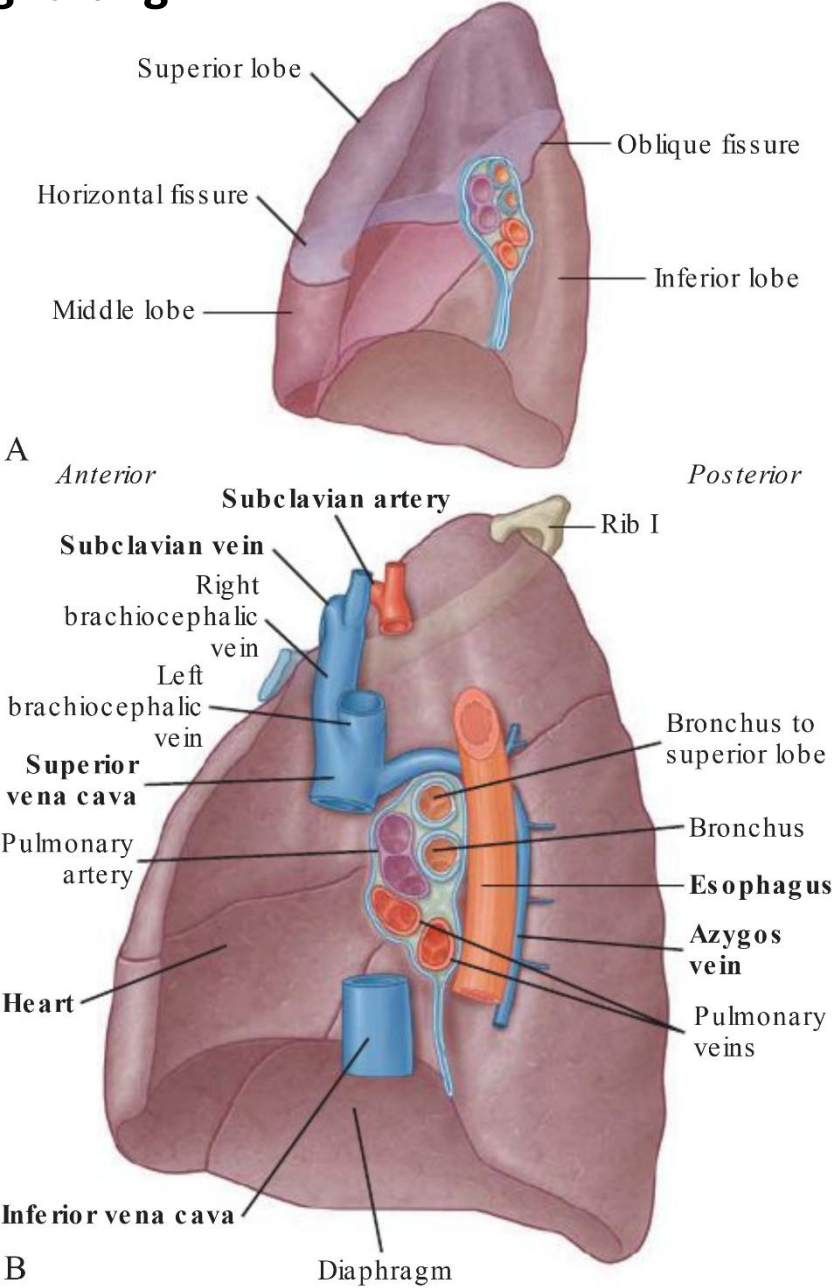

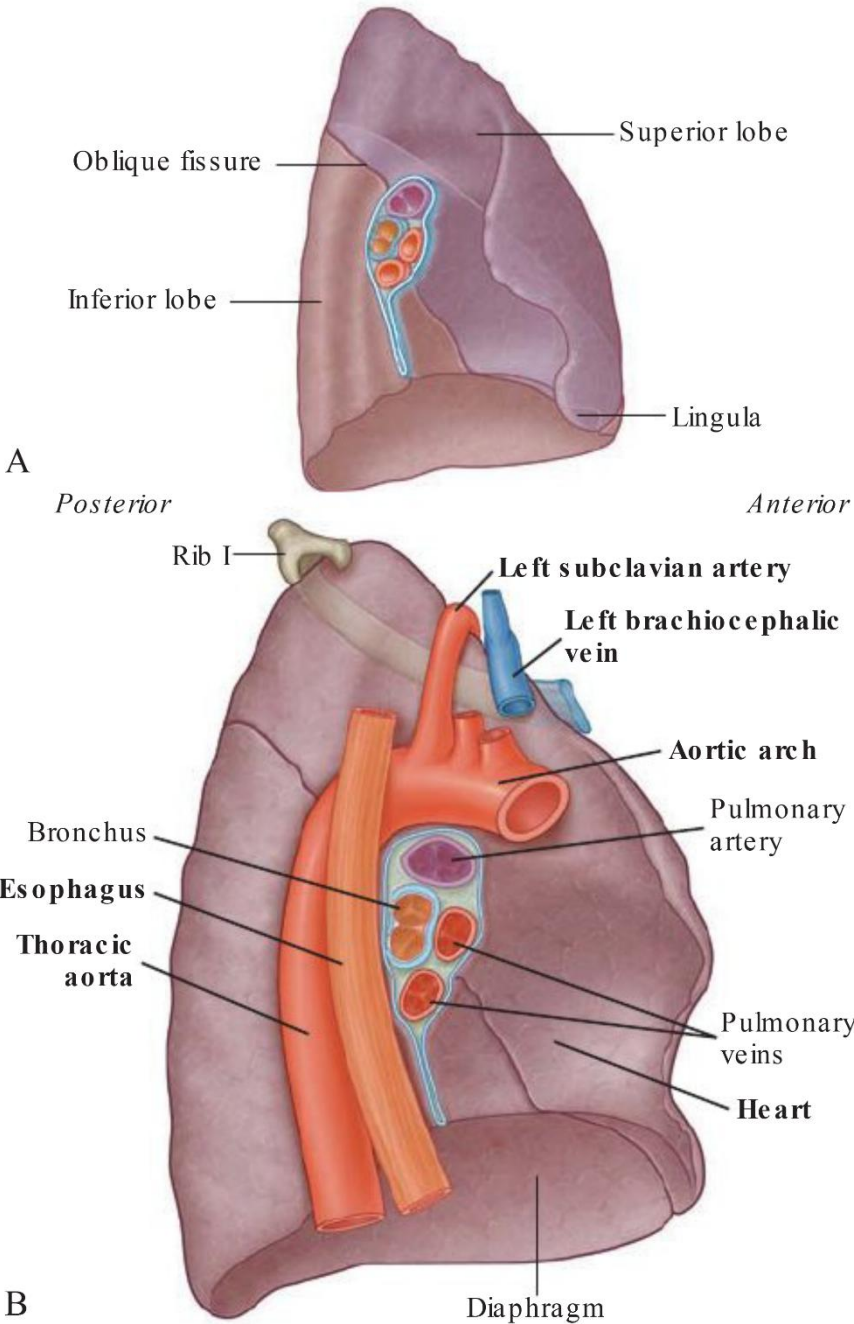

Major structures related to the lung

Source: Gray's Basic Anatomy



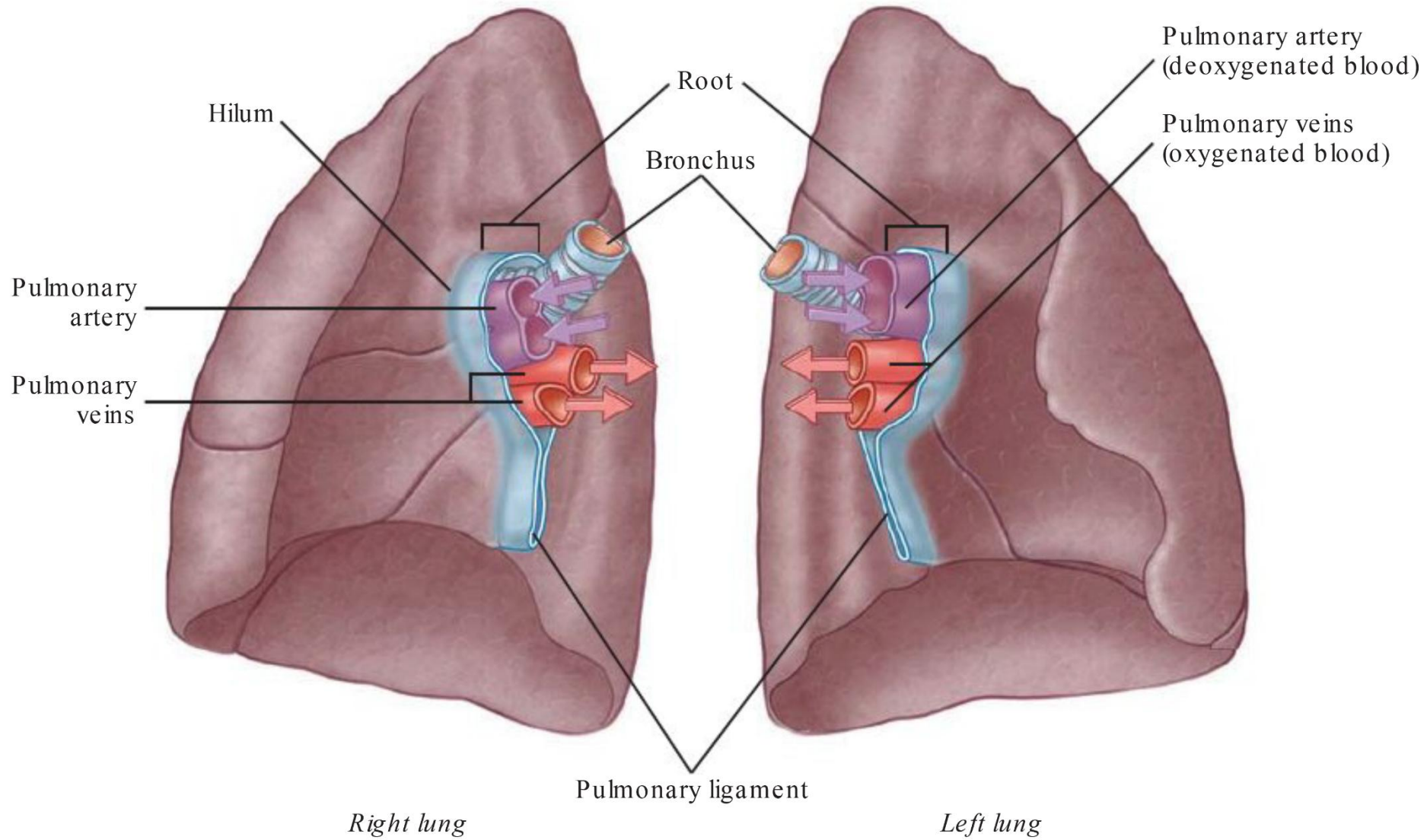

Roots and hila of the lungs